Forearm Muscle Diagram Template

Anterior Compartment

Superficial Layer

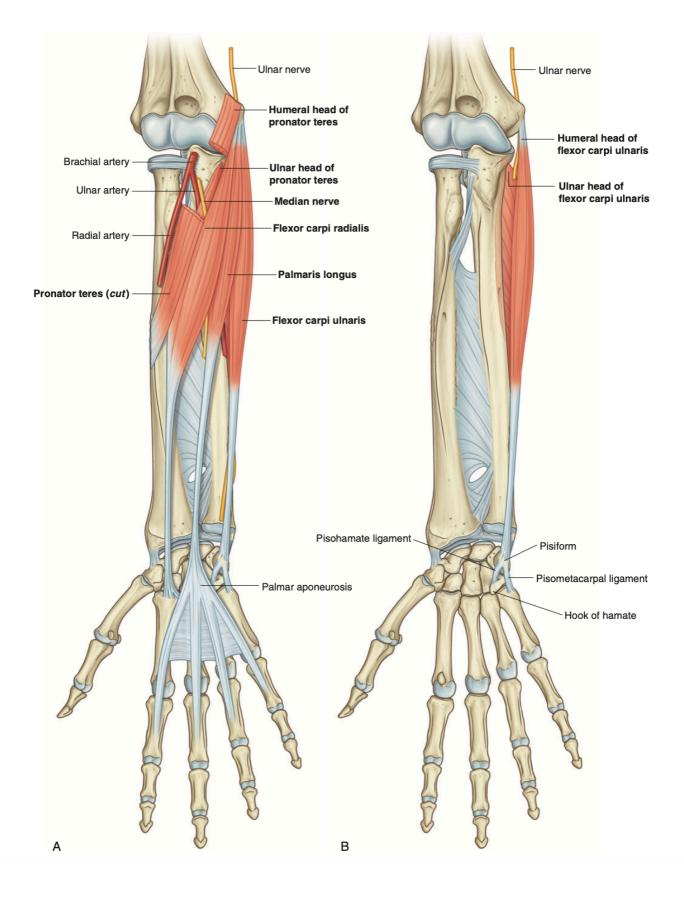

Intermediate and Deep Layer

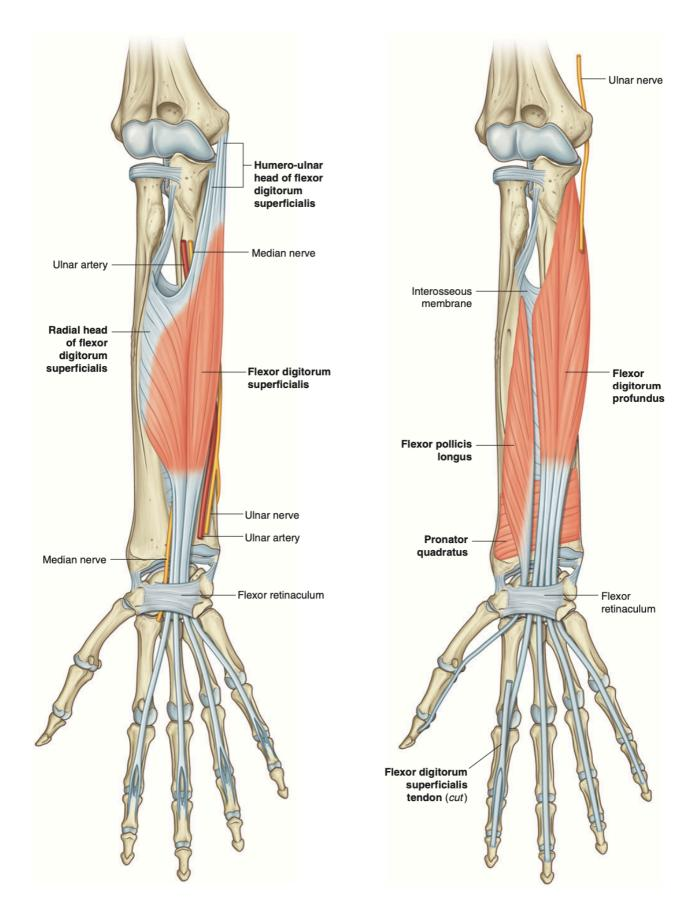

Posterior Compartment

Superficial Layer

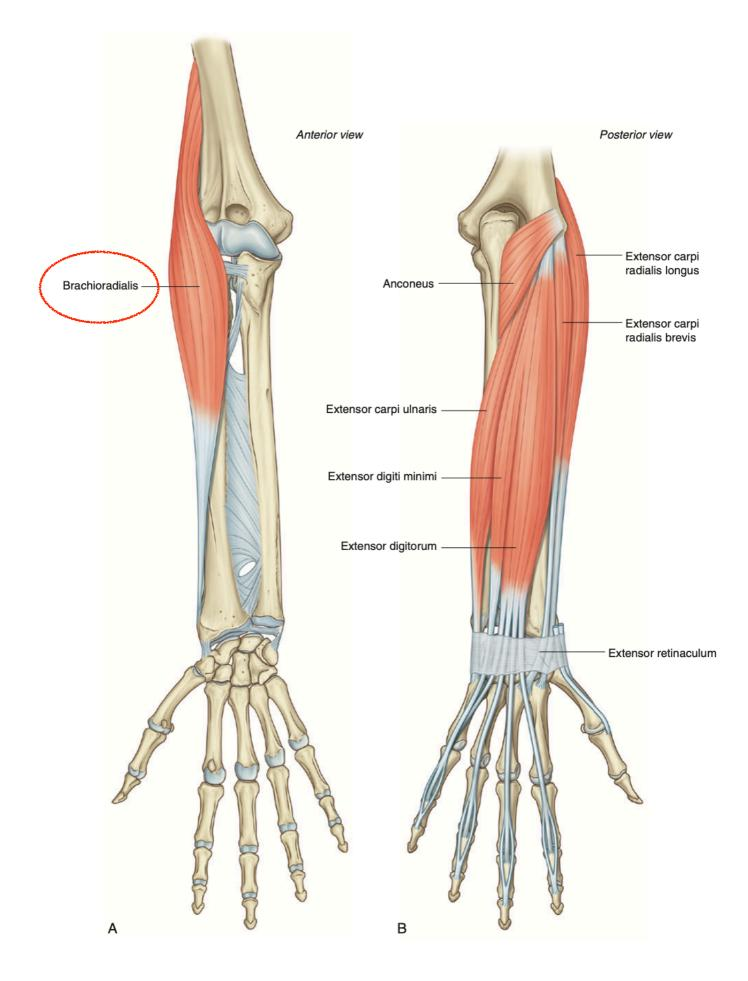

Deep Layer

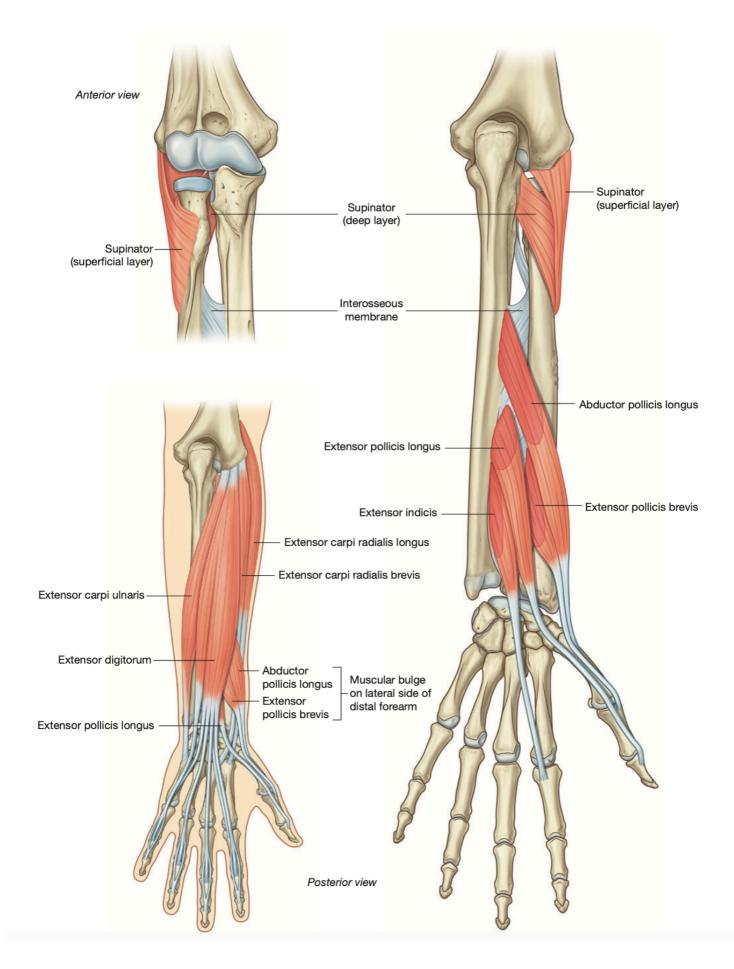

Source: Drake, R. L., Vogl, W., & Mitchell, A. W. M. (2024). *Gray's anatomy for students* (Fifth Edition ed.). Elsevier.

Additional Note: