# Chest Muscle Diagram

## Pectoralis Major, Pectoralis Minor, Serratus Anterior



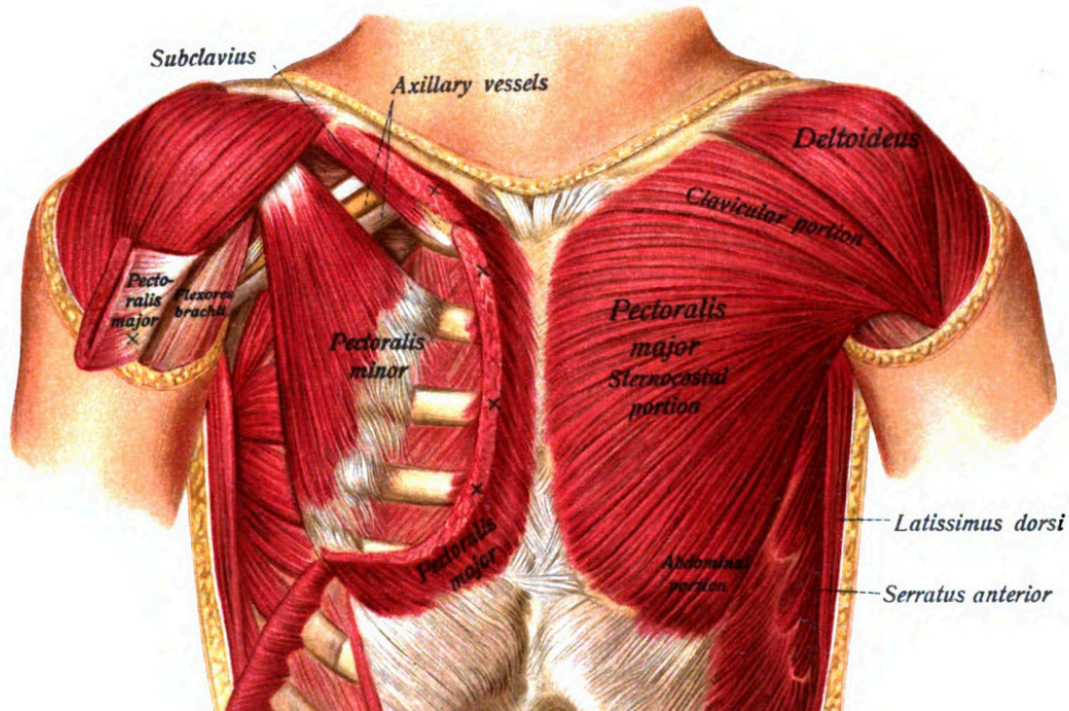

Source: By Dr. Johannes Sobotta - Sobotta's Atlas and Text-book of Human Anatomy 1909, Public Domain, <https://commons.wikimedia.org/w/index.php?curid=29817258>

## Subclavius

Labeled red in the following diagram



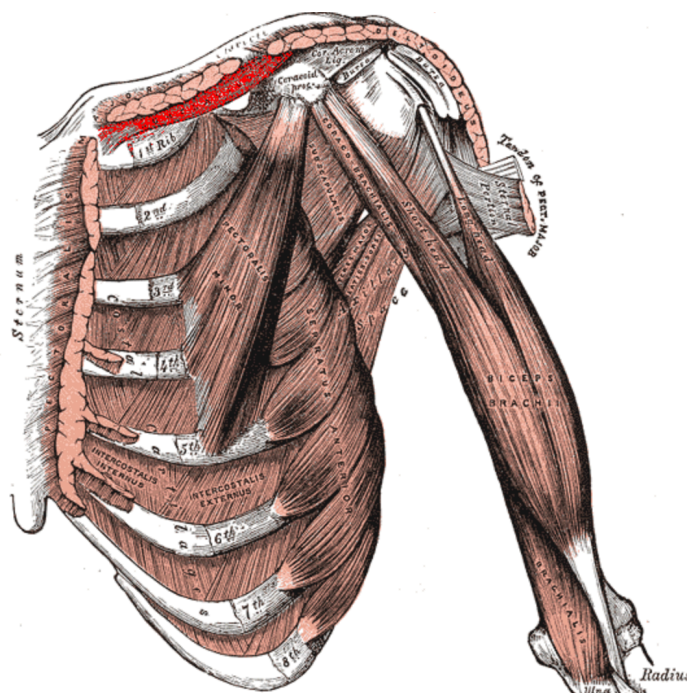

Source: By Henry Vandyke Carter - Henry Gray (1918) Anatomy of the Human Body (See &quot;Book&quot;

section below) [Bartleby.com](http://Bartleby.com): Gray's Anatomy, Plate 411 Originally loaded into EN:wiki  
en:Image:Gray411subclavius.png, Public Domain, <https://commons.wikimedia.org/w/index.php?curid=4263041>

## Additional Notes: